





US

X

US ARMY

US ARMY

US











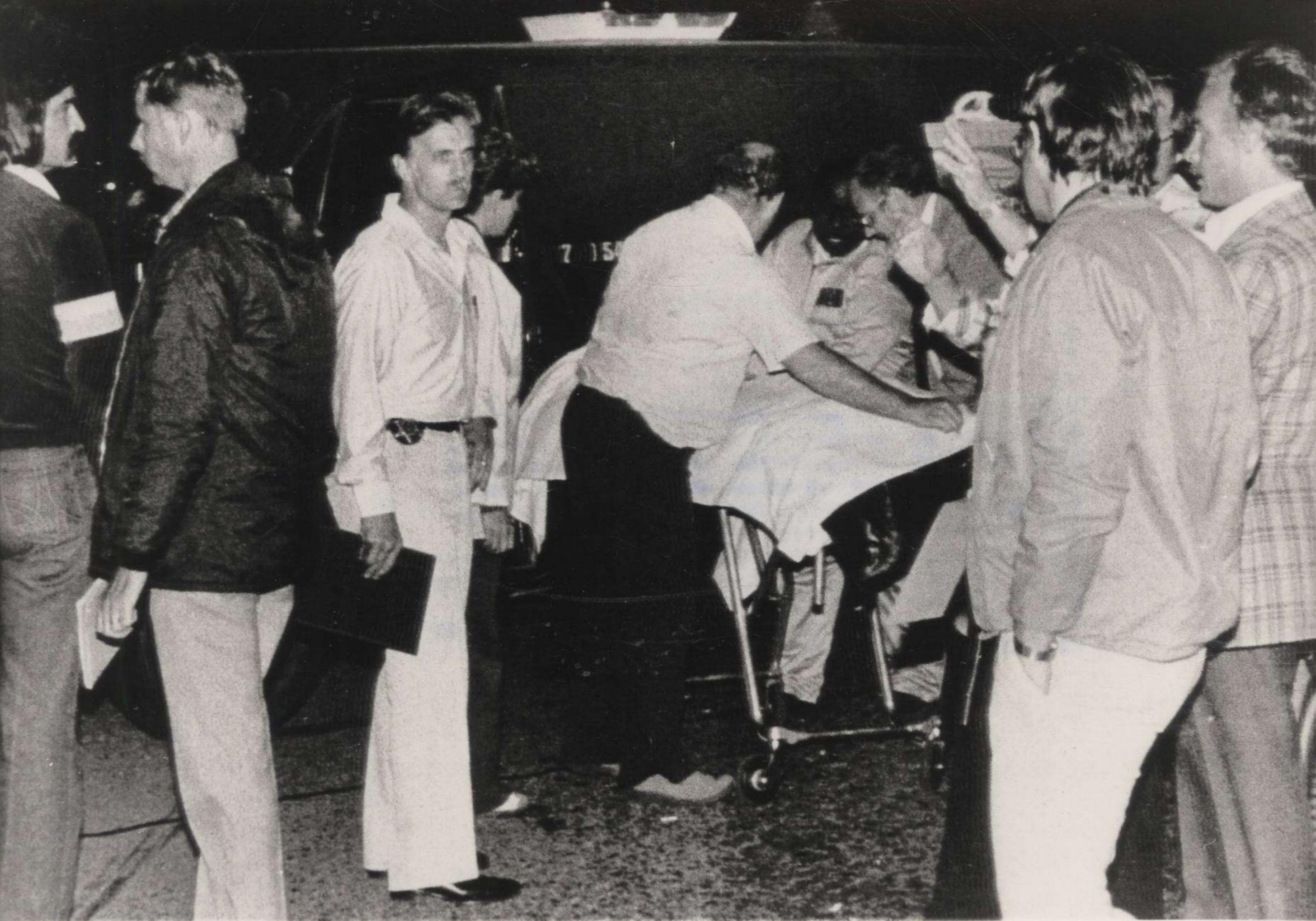

Pope's Wounds

Front View

Wounded
In
Right
Forearm

Abdominal
Cavity
Struck

Left
Index
Finger
Injured

AP

